Twitter Thread by Anthony J Leonardi, PhD, MildS

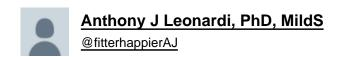



I'm not liking this.

A 14 month old child who passed from Covid-19 had brain spongiosis on autopsy.

In this publication on K18 mice, sars cov 2 caused spongiosis as well.

In the final publication the amount of virus was decreased and the spongiosis was not in the mice. https://t.co/T1yRwSH20A

This is the final publication in mice https://t.co/1zf9qk9rRz